

**Open Access** 

# Revision Total Knee Arthroplasty due to Rheumatoid Arthritis after Unicompartmental Knee Arthroplasty: A Case Report

#### Kazue Hayakawa<sup>\*</sup>, Hideki Date, Sho Nojiri and Harumoto Yamada

#### Department of Orthopedic Surgery, Fujita Health University School of Medicine, Toyoake, Aichi, Japan

\*Corresponding author: Kazue Hayakawa, MD, PhD, Department of Orthopedic Surgery, Fujita Health University School of Medicine, Dengakugakubo, Kutsukake-cho, Toyoake, Aichi, 470-1192, Japan, Tel: +81-562-93-2169, +81-562-93-9252; E-mail: hkazue@fujita-hu.ac.jp

Rec date: January 28, 2016; Acc date: February 11, 2016; Pub date: February 20, 2016

**Copyright:** © 2016 Hayakawa K, et al. This is an open-access article distributed under the terms of the Creative Commons Attribution License, which permits unrestricted use, distribution, and reproduction in any medium, provided the original author and source are credited.

#### Abstract

**Objective:** We report a rare case of revision total knee arthroplasty (TKA) for monoarthritis of the knee due to rheumatoid arthritis (RA). The patient underwent revision surgery at 8 years and 7 months after left unicompartmental knee arthroplasty (UKA).

**Case:** The patient was a 72-year-old woman. She subsequently presented to the previous hospital with left knee pain of spontaneous onset at 7 years and 9 months after UKA. After 8 months of conservative treatment at that hospital, she was referred to our department for surgery due to exacerbation of left knee pain and swelling. Bacteriological examination of the synovial fluid was negative, and no crystals were found by microscopic examination. When the Knee Society score was determined, the knee score was 43 points and the function score was 45 points. No periprosthetic radiolucent lines were observed and there was no loosening. Erosion of the lateral femoral and tibial condyles was observed. Based on these laboratory data obtained at the initial examination, RA was suspected. However, the patient had monoarthritis, and her score according to the 2010 American College of Rheumatology (ACR) / European League Against Rheumatism (EULAR) classification criteria for RA was only 5 points. RA was diagnosed by histopathological examination of the synovium. Detailed investigation with bone scintigraphy and gallium scintigraphy did not identify inflammation of any other joints.

**Discussion:** Revision TKA is likely to increase in the future because of more patients undergoing UKA and an increase in the age of onset of RA. If knee pain occurs in patients after UKA, monoarthritis due to RA should be considered as a possibility. Accordingly, we should follow patients after UKA while keeping the possibility of RA in mind.

**Keywords:** Monoarthritis; Revision; Rheumatoid arthritis; Total knee arthroplasty; Unicompartmental arthroplasty

## Introduction

Unicompartmental knee arthroplasty (UKA) is less invasive than total knee arthroplasty (TKA), and is performed in many patients including elderly and non-obese persons. It has been reported that the indications for UKA are an intact anterior cruciate ligament (ACL), intact contralateral cartilages, and absence of inflammatory diseases such as rheumatoid arthritis (RA) [1].

We report a case of revision TKA after UKA following the onset of left knee arthritis caused by RA at approximately 8 years after the initial operation.

### **Case report**

The patient was a 72-year-old woman whose chief complaint was left knee pain. She has a past history of asthma, but no history of arthritis. In January 2006 (at 64 years old), she had undergone left medial UKA (Oxford\*, Biomet, Warsaw, IN, USA) at another hospital. At that time, rheumatoid factor (RF) was negative and the outcome of surgery was satisfactory. She subsequently presented to the previous hospital with left knee pain of spontaneous onset at 7 years and 9 months after UKA. After 8 months of conservative treatment at that

hospital, she was referred to our department for surgery due to exacerbation of left knee pain and swelling. She had no symptoms such as morning stiffness of the hands.

#### Findings at the first visit

**Examination of the left knee joint**: The joint was tender and swollen. The range of motion (ROM) was 0 degrees of extension and 130 degrees of flexion, with a floating patellar. The aspirated synovial fluid (20 mL) was yellow and slightly cloudy. Bacteriological examination of the synovial fluid was negative, and no crystals were found by microscopic examination. When the Knee Society Score was determined, the knee score was 43 points and the function score was 45 points.

**Systemic findings**: There was no tenderness or swelling of other joints.

**Findings on plain X-ray films of the left knee**: No periprosthetic (Figure 1) radiolucent lines were observed and there was no loosening. Erosion of the lateral femoral and tibial condyles was observed.

Laboratory test results: white blood cell (WBC)  $6700/\mu$ L, uric acid 3.8 mg/dL, hemoglobin (Hb) A1c 6.2%, c-reactive protein (CRP) 3.6 mg/dL, erythrocyte sedimentation rate (ESR)129 mm/h, RF 101 U/mL, immunoglobulin G (IgG) 2451 mg/dL, matrix metalloproteinase-3 (MMP-3) 732.2 ng/mL, anti-cyclic citrullined peptide(CCP) antibody

190.3U/mL, creatine phosphokinase (CPK) 153 u/L, alkaline phosphatase (ALP) 308 U/L, Ca 8.6 mg/dL, P 3.3 mg/dL, cancer antigen (CA)-125 13.2 U/mL, CA19-9 4.2 U/mL, carcinoembryoric antigen (CEA) 1.9 ng/mL, superconducting conductor (SCC) 0.7 mg/mL, bone-specific ALP 11.5  $\mu$ g/L, these based on these laboratory data obtained at the initial examination, RA was suspected. However, the patient had monoarthritis, and her score according to the 2010 American College of Rheumatology (ACR)/European League Against Rheumatism (EULAR) classification criteria for RA was only 5 points, so a definite diagnosis of RA was not made.

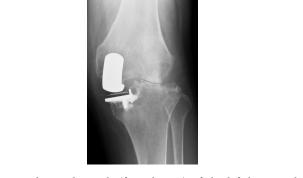

Figure 1: Plain radiograph (frontal view) of the left knee at the initial visit to our department Erosion of the lateral condyles was observed.

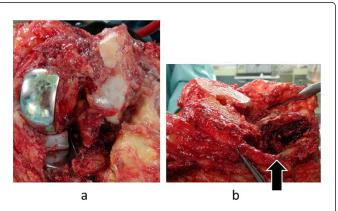

**Figure 2:** Intraoperative findings during revision left TKA (8 years and 7 months after UKA and 10 months after the onset of monoarthritis). a. Prominent synovial outgrowths and lateral condylar erosion, b. Tibial defect 25 mm in depth.

## **Operative findings**

The patient underwent revision TKA at 10 months after the onset of left knee arthritis (8 years and 7 months after UKA). There was marked outgrowth of the synovium in the left knee joint, and erosion of the lateral condyles of the femur and tibia (Figure 2a). The ACL was intact, and backward gliding of the polyethylene insert was observed with no loosening of the components. The posterior cruciate ligament (PCL) was also intact. A defect 25 mm in depth was observed in the proximal medial surface of the tibia (Figure 2b). Revision TKA was done with a NexGen\* PCL-retaining (CR) Flex (Zimmer, Warsaw, IN, USA). The tibial component was cemented with 10 mm medial and 5 mm lateral

augmentation using a stem extension that was 12 mm in diameter and 100 mm in length. A 12 mm thick polyethylene insert was used, and the patella was not replaced (Figure 3).

## Histopathological examination of the synovium

The synovial tissue resected at revision surgery showed papillary growth with infiltration of lymphocytes and plasma cells, as well as fibrin clot formation, which were findings that suggested active RA (Figure 4).

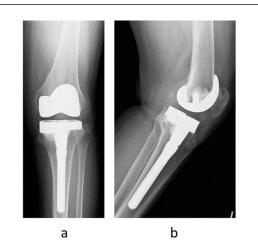

**Figure 3:** Plain radiographs obtained after left revision TKA. a. Frontal view b. Lateral view.

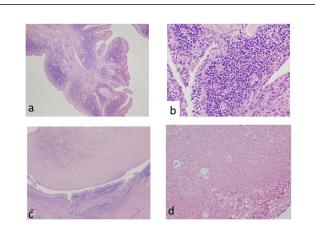

**Figure 4:** Histopathological features of the resected synovium. The findings suggested active RA. a. Papillary synovial proliferation, b. Lymphocyte and plasma cell infiltration, c. Fibrin/synovial growth, d. Fibrin clot.

### **Postoperative course**

Bone scintigraphy (Figure 5a) and gallium scintigraphy (Figure 5b) did not identify any inflammation elsewhere in the body.

Pain in the left knee joint resolved after revision TKA and the patient was made good progress. Medical therapy for RA was considered, but disease modified anti-rheumatic drugs (DMARDs)

such as methotrexate were not prescribed because the patient had a high Krebs von den Lungen-6 (KL-6) level (981 U/mL) and there was no arthritis of other joints.

However, pain and swelling of the right knee joint appeared 5 months after revision surgery (9 years after UKA), so oral administration of salazosulfapyridine was started. Her right knee pain persisted, and right TKA was performed 7 months after revision surgery. Histopathological examination of the synovium resected from the right knee also revealed findings typical of RA. After the onset of right knee arthritis, the patient satisfied the 2010 ACR/EULAR classification criteria for RA. On examination at 13 months after revision TKA of the left knee (6 months after right TKA), she had no knee joint pain. The ROM was 0 degrees of extension/120 degrees of flexion for the left knee. Assessment of the Knee Society score showed that the knee score was 91 points and the function score was 75 points. Arthritis was not observed in other joints and the outcome was satisfactory.

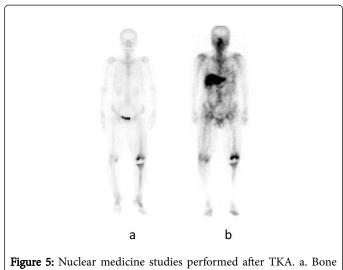

**rigure 5:** Nuclear medicine studies performed after TKA. a. Bone scintigraphy, b. Gallium scintigraphy, Active inflammation was only observed in the left knee joint, but not in other regions/joints.

# Discussion

With regard to the results of TKA and UKA, a 27-year registry study of 4,713 patients in Finland showed that the 10-year survival rate of the prosthesis was 93.3% after TKA versus 80.6% after UKA, indicating that the outcome was inferior for UKA compared with TKA [2]. However, it has been reported that better results can be obtained with UKA if the surgical indications are followed carefully. Barrett et al. described the importance of observing the indications for UKA [3], while Katsuragawa et al. reported that excluding active arthritis before surgery is required for successful UKA [4]. In addition, Berend et al. reported that the failure rate of UKA increases when the body mass index (BMI) of the patient exceeds 32 kg/m [2,5].

Katsuragawa et al. found that UKA was unsatisfactory in 13% of patients 3). Among the reasons for inferior results, aseptic loosening is reported to be the most frequent, while progression of arthritis in other compartments (lateral or patellofemoral joint) is also a problem [6-12]. Other causes that have been reported include instability, infection,

arthrofibrosis, persistent pain, polyethylene wear, and fracture, but there have been no reports of RA leading to revision surgery [6-12].

Occurrence of RA is rare after UKA. Tada et al. reported the onset of RA in 1 out of 382 knees after off-label UKA [13]. In addition, Goto et al. reported RA in 2 patients (2 knees) out of 109 patients (115 knees) at 3 years and 1 year after surgery, respectively, with both patients being followed up [14]. In our patient, UKA was performed initially because RA was excluded by a negative RF test and the absence of other joints with arthritis. Since left knee function was good for nearly 8 years after UKA and arthritis affecting other joints was not observed for 9 years, we concluded that revision TKA was performed for RA monoarthritis in our patient.

Monoarthritis is not usually caused by RA and its diagnosis is difficult. Binard et al. reported that RA was not diagnosed in patients with early monoarthritis and no previous history of arthritis [15]. In contrast, Jeong et al. reported that RA was eventually diagnosed in 18.1% of patients who had monoarthritis, with detection of anti-CCP antibody, RF and bone erosions being useful for making the diagnosis [16]. Tanaka et al. found progression to RA after 6 months or longer in 14% of patients with knee joint edema, and stated that elevation of interleukin (IL)-1β and IgG-RF in synovial fluid was useful for diagnosis [17]. In our patient, histopathological findings indicated that monoarthritis of the knee was due to RA not satisfying the ACR/ EULAR classification criteria. She had monoarthritis of the left knee with no prior history of arthritis, but her monoarthritis progressed to RA satisfying the 2010 ACR/EULAR classification criteria after arthritis also affected the right knee. This outcome was different from the findings of Binard et al. [15].

In our patient, adequate treatment for RA was not provided because of delay in making the diagnosis, the high KL-6 level, and no arthritis affecting other joints. If she had received effective treatment for RA after the onset of monoarthritis, revision TKA or RA of the right knee might have been prevented. Revision TKA is likely to increase in the future because of more patients undergoing UKA and an increase in the age of onset of RA. Therefore, early treatment should be provided in similar cases.

TKA is recommended for revision surgery after UKA [18]. Saragaglia et al. [19] reported that TKA was conducted for revision surgery in 87% of 426 joints, (posterior stabilized(PS) type in 62.7%, CR type in 33.2%, and rotating hinge in 4.1%), while ipsilateral UKA was done in 7.7%, and they recommended TKA due to difficulty in using a similar implant for revision [19]. Our patient had a lateral bone defect with intact PCL, so revision surgery was performed with CR type TKA using augmentation and stem extension.

# Conclusion

We reported a rare case of revision TKA for monoarthritis of the knee due to RA after UKA. If knee pain occurs after UKA, RA monoarthritis should be considered because this surgery is being performed at a younger age, the number of operations is increasing, and onset of RA at an advanced age is being recognized in some cases. If RA occurs after UKA, early treatment is necessary to prolong the survival of the implant and prevent inflammation of other joints. Accordingly, we should follow patients after UKA while keeping the possibility of RA in mind.

## Acknowledgments

None

## References

- 1. Akizuki S (2009) New era of UKA: history of innovation and indication developed by clinical outcomes. Rinsho Seikei Geka 52: 339-345.
- Niinimäki T, Eskelinen A, Mäkelä K, Ohtonen P, Puhto AP, et al. (2014) Unicompartmental knee arthroplasty survivorship is lower than TKA survivorship: a 27-year Finnish registry study. Clin Orthop Relat Res 472: 1496-1501.
- Barrett WP, Scott RD (1987) Revision of failed unicondylar unicompartmental knee arthroplasty. J Bone Joint Surg Am 69: 1328-1335.
- 4. Katsuragawa Y, Yamamoto T (2014) Complications after medial unicompartmental knee arthroplasty. JOSKAS 39: 458-463.
- Berend KR, Lombardi AV Jr, Adams JB (2007) Obesity, young age, patellofemoral disease, and anterior knee pain: identifying the unicondylar arthroplasty patient in the United States. Orthopedics 30: 19-23.
- Böhm I, Landsiedl F (2000) Revision surgery after failed unicompartmental knee arthroplasty: a study of 35 cases. J Arthroplasty 15: 982-989.
- Aleto TJ, Berend ME, Ritter MA, Faris PM, Meneghini RM (2008) Early failure of unicompartmental knee arthroplasty leading to revision. J Arthroplasty 23: 159-163.
- 8. Saragaglia D, Estour G, Nemer C, Colle PE (2009) Revision of 33 unicompartmental knee prostheses using total knee arthroplasty: strategy and results. Int Orthop 33: 969-974.
- 9. O'Donnell TM, Abouazza O, Neil MJ (2013) Revision of minimal resection resurfacing unicondylar knee arthroplasty to total knee arthroplasty: results compared with primary total knee arthroplasty. J Arthroplasty 28: 33-39.

- 10. Epinette JA, Brunschweiler B, Mertl P, Mole D, Cazenave A; French Society for Hip and Knee (2012) Unicompartmental knee arthroplasty modes of failure: wear is not the main reason for failure: a multicentre study of 418 failed knees. Orthop Traumatol Surg Res 98: S124-130.
- 11. Sierra RJ, Kassel CA, Wetters NG, Berend KR, Della Valle CJ, et al. (2013) Revision of unicompartmental arthroplasty to total knee arthroplasty: not always a slam dunk! J Arthroplasty 28: 128-132.
- Citak M, Dersch K, Kamath AF, Haasper C, Gehrke T, et al. (2014) Common causes of failed unicompartmental knee arthroplasty: a singlecentre analysis of four hundred and seventy one cases. Int Orthop 38: 961-965.
- Tada M, Inui K, Yoshida H, Yoshida K (2008) Revision of Oxford phase 3 unicompartmental knee arthroplasty-Clinical results of 14 cases. Cent Jpn J Orthop Traumat 51: 869-870.
- 14. Goto T, Nakagawa H (2014) Clinical results of unicompartmental knee arthroplasty. JOSKAS 39: 392-393.
- Binard A, Alassane S, Devauchelle-Pensec V, Berthelot JM, Jousse-Joulin S, et al. (2007) Outcome of early monoarthritis: a followup study. J Rheumatol 34: 2351-2357.
- 16. Jeong H, Kim AY, Yoon HJ, Park EJ, Hwang J, et al. (2014) Clinical courses and predictors of outcomes in patients with monoarthritis: a retrospective study of 171 cases. Int J Rheum Dis 17: 502-510.
- 17. Tanaka N, Yamada Y, Sakahashi H, Sato E, Ishii S (2001) Predictors of rheumatoid arthritis in patients who have monoarthritis in a knee joint. Mod Rheumatol 11: 61-64.
- Dudley TE, Gioe TJ, Sinner P, Mehle S (2008) Registry outcomes of unicompartmental knee arthroplasty revisions. Clin Orthop Relat Res 466: 1666-1670.
- Saragaglia D, Bonnin M, Dejour D, Deschamps G, Chol C, et al. (2013) Results of a French multicentre retrospective experience with four hundred and eighteen failed unicondylar knee arthroplasties. Int Orthop 37: 1273-1278.

Page 4 of 4