

Breast Carcinoma Metastases Mimicking MS Lesions

*Kresimir Dolic

Department of Radiology, University Hospital Split, Croatia

*Corresponding author: Kresimir Dolic, Department of Radiology, University Hospital Split, Spinciceva 1, 21000 Split, Croatia, Tel: 0038521556243, E-mail: kdolic@bnac.net, kresimir.dolic@st.t-com.hr

Copyright: © 2014 Dolic K, et al. This is an open-access article distributed under the terms of the Creative Commons Attribution License, which permits unrestricted use, distribution, and reproduction in any medium, provided the original author and source are credited.



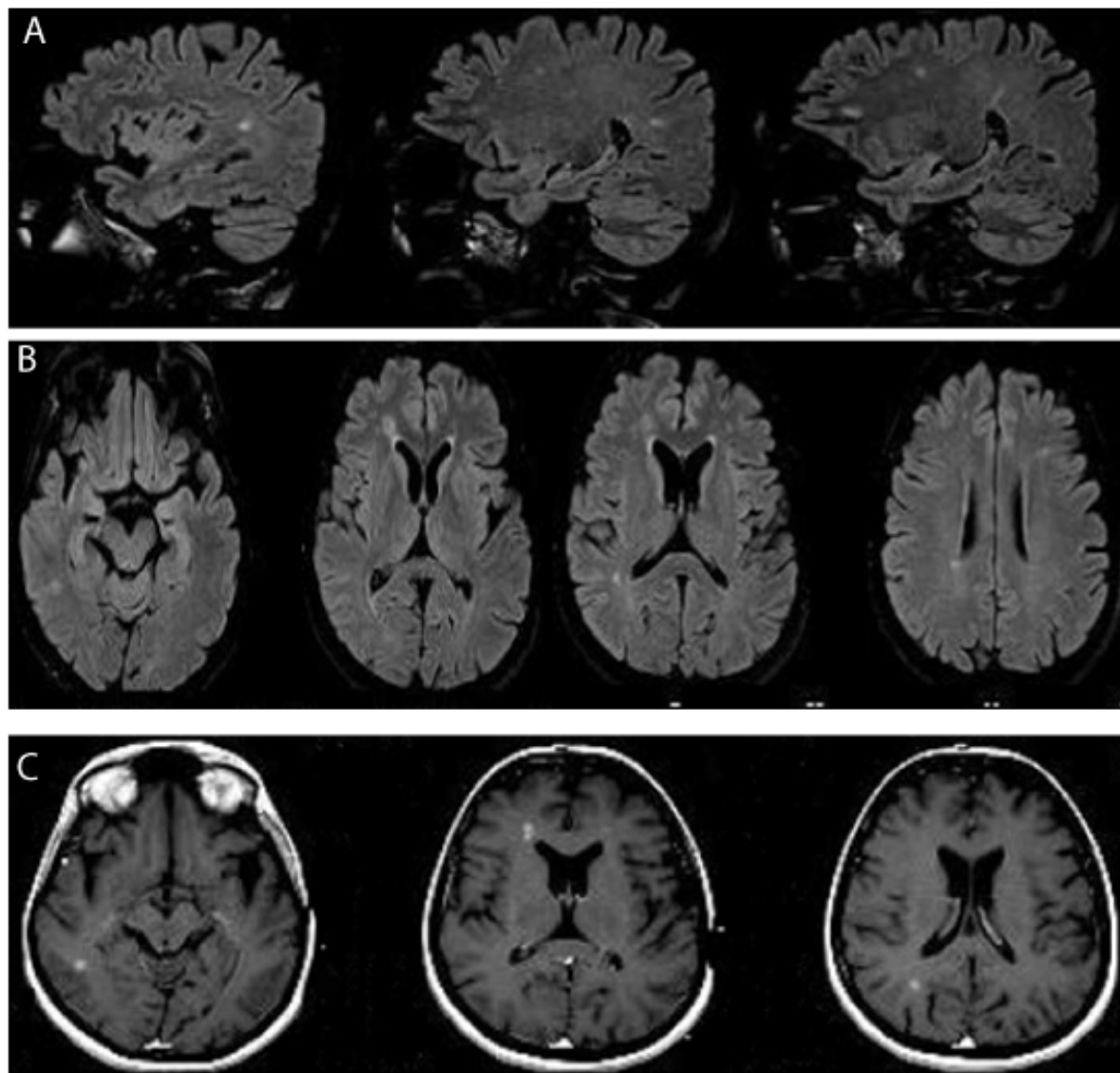

The images depicts 53 year old female with trigeminal schwannoma positive history of grade 3 breast carcinoma. A: Sag FLAIR; B: Axial FLAIR; C: T1 postGd.