

Intra Oral Image of Dental Fluorosis

Amal H Abuaffan*

Department of Orthodontic, Pedodontics and Preventive Dentistry, Faculty of Dentistry, Khartoum University, Khartoum, Sudan

* **Corresponding author:** Amal H Abuaffan, Department of Orthodontic, Pedodontics and Preventive Dentistry, Faculty of Dentistry, Khartoum University, Khartoum, Sudan, Tel: +249912696035; E-mail: amalabuaffan@yahoo.com

Clinical Presentation

Intra oral image for Sudanese lady 25 years old with the following problems: Intra oral image for Sudanese lady 25 years old with the following problems: Sever dental fluorosis in the upper anterior teeth and normal lower one. Angle CI: II molar right side and CI: I left side. Sever increase in the horizontal over bite 18 mm and complete deep over bite. Peg shaped both upper lateral incisors (Figures 1-5).



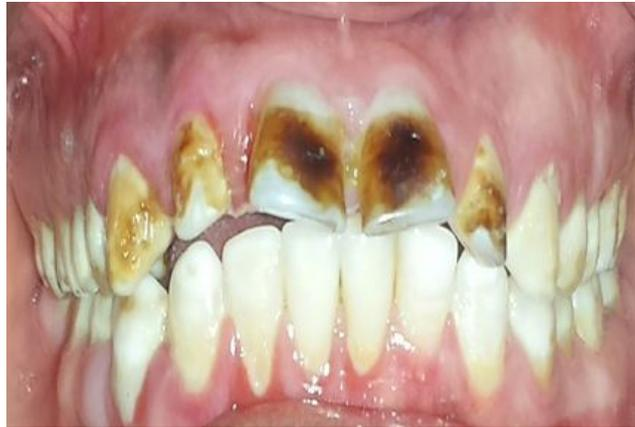

Figure 1: Sever dental fluorosis in the upper anterior teeth and normal lower one.



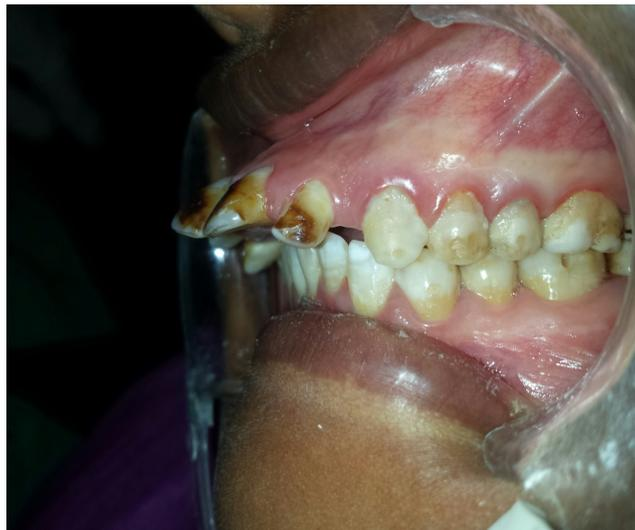

Figure 2: Angle CI: II molar right side and CI: I left side.



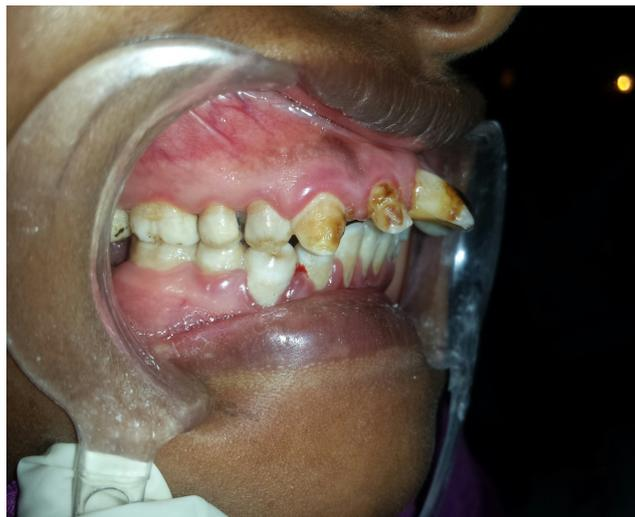

Figure 3: Sever increase in the horizontal over bite 18 mm and complete deep over bite.



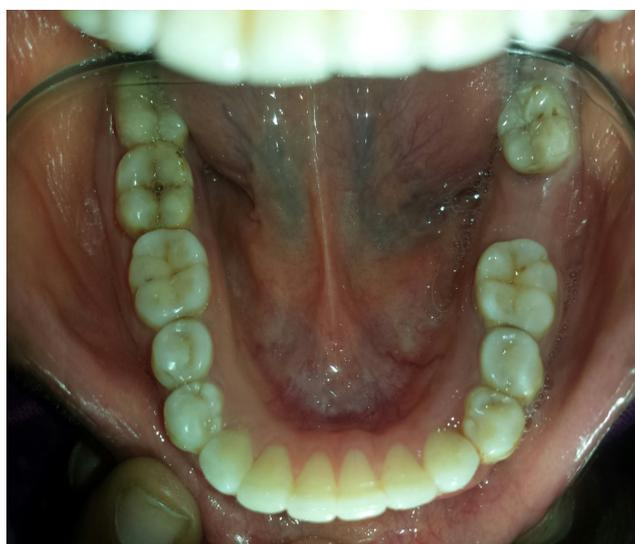

Figure 4: Peg shaped both upper lateral incisors.



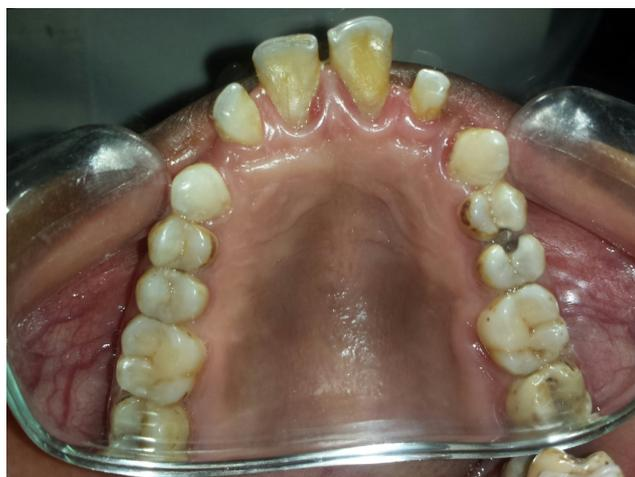

Figure 5: Spaced and proclined upper anterior teeth.